

Src inhibitor reduces permeability without disturbing vascularization and prevents bone destruction in steroid-associated osteonecrotic lesions in rabbits

He, Yi Xin; LIU, Jin; GUO, Baosheng; Wang, Yi Xiang; Pan, Xiaohua; LI, Defang; Tang, Tao; Chen, Yang; Peng, Songlin; BIAN, Zhaoxiang; Liang, Zicai; Zhang, Bao Ting; LYU, Aiping; ZHANG, Ge

Published in:
Scientific Reports

DOI:
[10.1038/srep08856](https://doi.org/10.1038/srep08856)

Published: 01/03/2015

[Link to publication](#)

Citation for published version (APA):

He, Y. X., LIU, J., GUO, B., Wang, Y. X., Pan, X., LI, D., Tang, T., Chen, Y., Peng, S., BIAN, Z., Liang, Z., Zhang, B. T., LYU, A., & ZHANG, G. (2015). Src inhibitor reduces permeability without disturbing vascularization and prevents bone destruction in steroid-associated osteonecrotic lesions in rabbits. *Scientific Reports*, 5, Article 8856. <https://doi.org/10.1038/srep08856>

General rights

Copyright and intellectual property rights for the publications made accessible in HKBU Scholars are retained by the authors and/or other copyright owners. In addition to the restrictions prescribed by the Copyright Ordinance of Hong Kong, all users and readers must also observe the following terms of use:

- Users may download and print one copy of any publication from HKBU Scholars for the purpose of private study or research
- Users cannot further distribute the material or use it for any profit-making activity or commercial gain
- To share publications in HKBU Scholars with others, users are welcome to freely distribute the permanent publication URLs

Authors

Yi-Xin He, Jin Liu, Baosheng Guo, Yi-Xiang Wang, Xiaohua Pan, Defang Li, Tao Tang, Yang Chen, Songlin Peng, Zhaoxiang Bian, Zicai Liang, Bao-Ting Zhang, Aiping Lu, and Ge Zhang



OPEN

SUBJECT AREAS:

MECHANISMS OF
DISEASE

RHEUMATIC DISEASES

ENDOCRINOLOGY

Received

2 November 2014

Accepted

2 February 2015

Published

9 March 2015

Correspondence and
requests for materials
should be addressed to

B.-T.Z.

(zhangbaoting@cuhk.
edu.hk); A.L.(aipinglu@hkbu.edu.
hk) or G.Z. (zhangge@
hkbu.edu.hk)* These authors
contributed equally to
this work.

Src inhibitor reduces permeability without disturbing vascularization and prevents bone destruction in steroid-associated osteonecrotic lesions in rabbits

Yi-Xin He^{1,2,3,4,5,6*}, Jin Liu^{1,2,3,4,5*}, Baosheng Guo^{1,2,3,4,5,6*}, Yi-Xiang Wang⁷, Xiaohua Pan^{1,2,3,4,8}, Defang Li^{1,2,3,4,5,9}, Tao Tang^{1,2,3,4,10}, Yang Chen¹¹, Songlin Peng⁸, Zhaoxiang Bian^{1,2,3,4,5}, Zicai Liang⁵, Bao-Ting Zhang¹², Aiping Lu^{1,2,3,4,5,9} & Ge Zhang^{1,2,3,4,5,6}

¹Institute for Advancing Translational Medicine in Bone & Joint Diseases, School of Chinese Medicine, Hong Kong Baptist University, Hong Kong SAR, China, ²Hong Kong Baptist University Branch of State Key Laboratory of Chemo/Biosensing and Chemometrics of Hunan University, Hong Kong SAR, China, ³Shum Yiu Foon Shum Bik Chuen Memorial Centre for Cancer and Inflammation Research, Hong Kong Baptist University, Hong Kong SAR, China, ⁴Institute of Integrated Bioinformedicine & Translational Science, HKBU Shenzhen Research Institute and Continuing Education, Shenzhen, China, ⁵Academician Chen Xinzi Workroom for Advancing Translational Medicine in Bone & Joint Diseases, Kunshan RNAi Institute, Kunshan Industrial Technology Research Institute, Kunshan, Jiangsu, China, ⁶Hong Kong Baptist University - Northwestern Polytechnical University Joint Research Centre for Translational Medicine on Musculoskeletal Health in Space, Shenzhen, China, ⁷Department of Diagnostic Radiology and Organ Imaging, The Chinese University of Hong Kong, Hong Kong SAR, China, ⁸Department of Orthopedics, Second Hospital of Medical College of Ji Nan University, Shenzhen People's Hospital, 518020 Shenzhen, China, ⁹Institute of Basic Research in Clinical Medicine, China Academy of Chinese Medical Sciences, Beijing, China, ¹⁰Department of Obstetrics & Gynaecology, The Chinese University of Hong Kong, Hong Kong SAR, China, ¹¹Department of Orthopaedics and Traumatology, BaoAn Hospital affiliated to Southern Medical University & Shenzhen 8th People Hospital, Shenzhen, PR China, ¹²School of Chinese Medicine, The Chinese University of Hong Kong, Hong Kong SAR, China.

To examine the therapeutic effect of Src inhibitor on the VEGF mediating vascular hyperpermeability and bone destruction within steroid-associated osteonecrotic lesions in rabbits. Rabbits with high risk for progress to destructive repair in steroid-associated osteonecrosis were selected according to our published protocol. The selected rabbits were systemically administrated with either Anti-VEGF antibody (Anti-VEGF Group) or Src inhibitor (Src-Inhibition Group) or VEGF (VEGF-Supplement Group) or a combination of VEGF and Src inhibitor (Supplement & Inhibition Group) or control vehicle (Control Group) for 4 weeks. At 0, 2 and 4 weeks after administration, *in vivo* dynamic MRI, micro-CT based-angiography, histomorphometry and immunoblotting were employed to evaluate the vascular and skeletal events in different groups. The incidence of the destructive repair in the Anti-VEGF Group, Src-Inhibition Group and Supplement & Inhibition Group was all significantly lower than that in the Control Group. The angiogenesis was promoted in VEGF-Supplement Group, Src-Inhibition Group and Supplement & Inhibition Group, while the hyperpermeability was inhibited in Anti-VEGF Group, Src-Inhibition Group and Supplement & Inhibition Group. The trabecular structure was improved in Src-Inhibition Group and Supplement & Inhibition Group. Src inhibitor could reduce permeability without disturbing vascularization and prevent destructive repair in steroid-associated osteonecrosis.

Pulsed steroids are frequently prescribed for infectious diseases (e.g. Severe Acute Respiratory Syndrome, SARS) for life-saving and rheumatoid diseases (e.g. Systemic Lupus Erythematosus, SLE) for disease-modifying, respectively^{1,2}. Inevitably, steroid-associated osteonecrosis commonly occurs³. Subchondral collapse is an advanced stage of osteonecrosis that is challenging to our orthopedic surgeons as surgical prognosis of total joint replacement for treatment of collapsed joint is poor⁴.



The subchondral collapse is directly attributed to the dominant destructive repair, whereas no subchondral collapse is found in osteonecrotic patients undergoing reparative osteogenesis without destructive repair. The clinical bioimaging data have demonstrated that the histopathological features of the destructive repair in steroid-associated osteonecrosis can be characterized as continuous marrow edema (vascular event) closely coupled with persistent bone resorption (skeletal event)^{5,6}. Our previous work has already established a steroid-associated ON rabbit model with dominant destructive repair, and we observed high VEGF expression in the rabbits with dominant destructive repair⁷.

VEGF, first described as “vascular permeability factor”, contributes to tissue edema, as it is expressed within hours following ischemic injury in mouse model⁸. Direct evidence was that intravascular injection of VEGF into healthy mice induced endothelial gaps and subsequent vascular permeability⁹. Also, the VEGF family plays a paramount role in promoting angiogenesis or vasculogenesis, which may be induced by local hypoxic conditions to promote survival, migration, and proliferation of endothelial cells (including EPCs)¹⁰. So, VEGF may not only be associated with positive revascularization of damaged tissue but also may contribute to edema. On the other hand, in a rat femoral head model of vessel deprivation-induced osteonecrosis, high VEGF expression accounted for the striking bone resorption-related remodeling of necrotic debris early during repair, with subsequent substitution by newly formed bone^{11,12}. It is known that continuously high VEGF exposure, however, serves as a chemoattractant for osteoclasts to induce osteoclastogenesis for bone resorption *in vitro* through a matrix metalloproteinase 9-dependent mechanism, which is similar to signaling pathways involving RANKL^{13,14}.

Proto-oncogene tyrosine-protein kinase Src (encoded by the *c-src* gene) is a non-receptor tyrosine kinase localized to the cellular membrane, involved in the regulation of a range of cellular processes, including proliferation, adhesion, motility and survival¹⁵. For example, Src, as a downstream molecule of VEGF signaling, participates in mediating VEGF-induced vascular permeability in myocardial infarction mouse model⁹. Generally, Src family kinases (SFKs) representing a family of 9 similar proteins include Src, Blk, Fgr, Fyn, Hck, Lck, Lyn, Yes and Yrk¹⁵. The reviewed evidence just demonstrated selective requirement for Src kinases during VEGF-induced angiogenesis and vascular permeability. Briefly, mice lacking individual Src family kinases (e.g. Src) showed normal VEGF-induced angiogenesis, while mice deficient in Src showed no VEGF-induced vascular permeability. This suggests that VEGF-mediated angiogenesis requires SFK activity in general, whereas vascular permeability mediated by VEGF specifically depended on Src¹⁶. On the other hand, Src-deficient osteoclasts display decreased migration and fail to form a polarized ruffled membrane during bone resorption¹⁷. Furthermore, targeted disruption of Src in mice causes a defect in osteoclast-mediated bone resorption, leading to osteopetrosis¹⁸. Normal osteoclast function can be rescued by bone-specific expression of Src in Src knockout mice¹⁹. Similar results have been found *in vitro*^{20,21}. Suppression of Src also interferes with ion transport, which is required to solubilize bone mineral during bone resorption by osteoclasts²².

Our previous study showed that both VEGF and phosphorylated Src expression levels were elevated in ON rabbit model with destructive repair²³. On the other hand, our unpublished clinical data demonstrated that the VEGF level in serum and the phosphorylated Src expression in bone specimen from patients with osteonecrosis (hip joint replacement due to femoral head avascular necrosis) were remarkably higher than those from patients without osteonecrosis (hip joint replacement due to fracture) (Supplement 1).

Based on the previous research, we put forward our hypothesis that Src inhibitor blocking aberrant VEGF-Src signaling could inhibit both vascular event (continuous marrow edema) and skeletal

event (persistent bone resorption) of destructive repair but preserve VEGF-induced neovascularization in steroid-associated osteonecrosis. Our previously established steroid-associated ON rabbit model with dominant destructive repair was employed to test the hypothesis using our published bioimaging modalities and evaluation protocols, including perfusion MRI, microCT-based angiography and trabecular micro-architecture, light microscopy for bone histomorphometry, and immunoblotting of bone marrow tissue^{7,24–27}.

Results

Incidence of the Destructive Repair in Osteonecrotic Lesions. At 2 weeks after administration (4 weeks post-induction), the incidence of the destructive repair in the Anti-VEGF Group (1/8), Src-Inhibition Group (2/8) and Supplement & Inhibition Group (2/8) was all lower than that in the Control Group (5/8), whereas it was higher in the VEGF-Supplement Group (7/8) when compared to the Control Group. However, due to the sample size limitation, the difference was not statistically significant. At 4 weeks after administration (6 weeks post-induction), 10 of those 15 rabbits in Control group had dominant destructive repair, whereas 1 of 15, 2 of 15, 15 of 15 and 3 of 15 rabbits had dominant destructive repair in Anti-VEGF Group, Src-Inhibition Group, VEGF-Supplement Group and Supplement & Inhibition Group, respectively. The incidence of the destructive repair in the Anti-VEGF Group, Src-Inhibition Group and Supplement & Inhibition Group was all significantly lower than that in the Control Group, whereas it was significantly higher in the VEGF-Supplement Group (15/15) when compared to the Control Group. There are even 1 and 3 rabbits showed dominant reparative osteogenesis in the Src-Inhibition Group and Supplement & Inhibition Group respectively. The repair pattern in the rest of the rabbits can not be clearly identified. (Figure 1)

Measurement of Trabecular Structure in Osteonecrotic Lesions.

For trabecular structure of osteonecrotic lesions by micro-CT measurement, there is no difference in quantities of either small-sized (0.036 ~ 0.2 mm) or large-sized (0.2 ~ 0.4 mm) trabecular bone between Anti-VEGF Group and Baseline Group. Compared to that at Baseline, less large-sized and more small-sized trabecular bones were found in Control Group and VEGF-Supplement Group, whereas more large-sized and less small-sized trabecular bone were found in Src-Inhibition Group and Supplement & Inhibition Group. Apparently, the size distribution of the trabeculae shifted toward thinning in the Control Group when compared to the baseline, and it further shifted toward thinning in the VEGF-Supplement Group when compared to the Control Group, whereas it hardly shifted in the Anti-VEGF Group or shifted toward moderately thickening in Src-Inhibition Group and Supplement & Inhibition Group when compared to the baseline. (Figure 2)

Vascular Function Index. Time-course changes in dynamic MRI-derived vasculature function index are shown in Figure 3. For the vascularization index (peak enhancement percentage, PEP), a significantly different pattern of PEP change over time in VEGF-Supplement Group, Supplement & Inhibition Group and Anti-VEGF Group compared to Control Group was evidenced by the Two-way repeat measures ANOVA ($P < 0.05$ for interaction between ‘Time’ and ‘Group’). The PEP in the VEGF-Supplement Group and Supplement & Inhibition Group increased continuously and significantly from baseline at 2 weeks and 4 weeks post-administration (25% for VEGF-Supplement Group, 30% for Supplement & Inhibition Group at week 2 and 32% for VEGF-Supplement Group, 35% for Supplement & Inhibition Group at week 4, $P < 0.05$ for all); while it decreased continuously from Baseline in Anti-VEGF Group at 2 weeks and 4 weeks post-administration (−20% at week 2 and −28% at week 4, $P < 0.05$

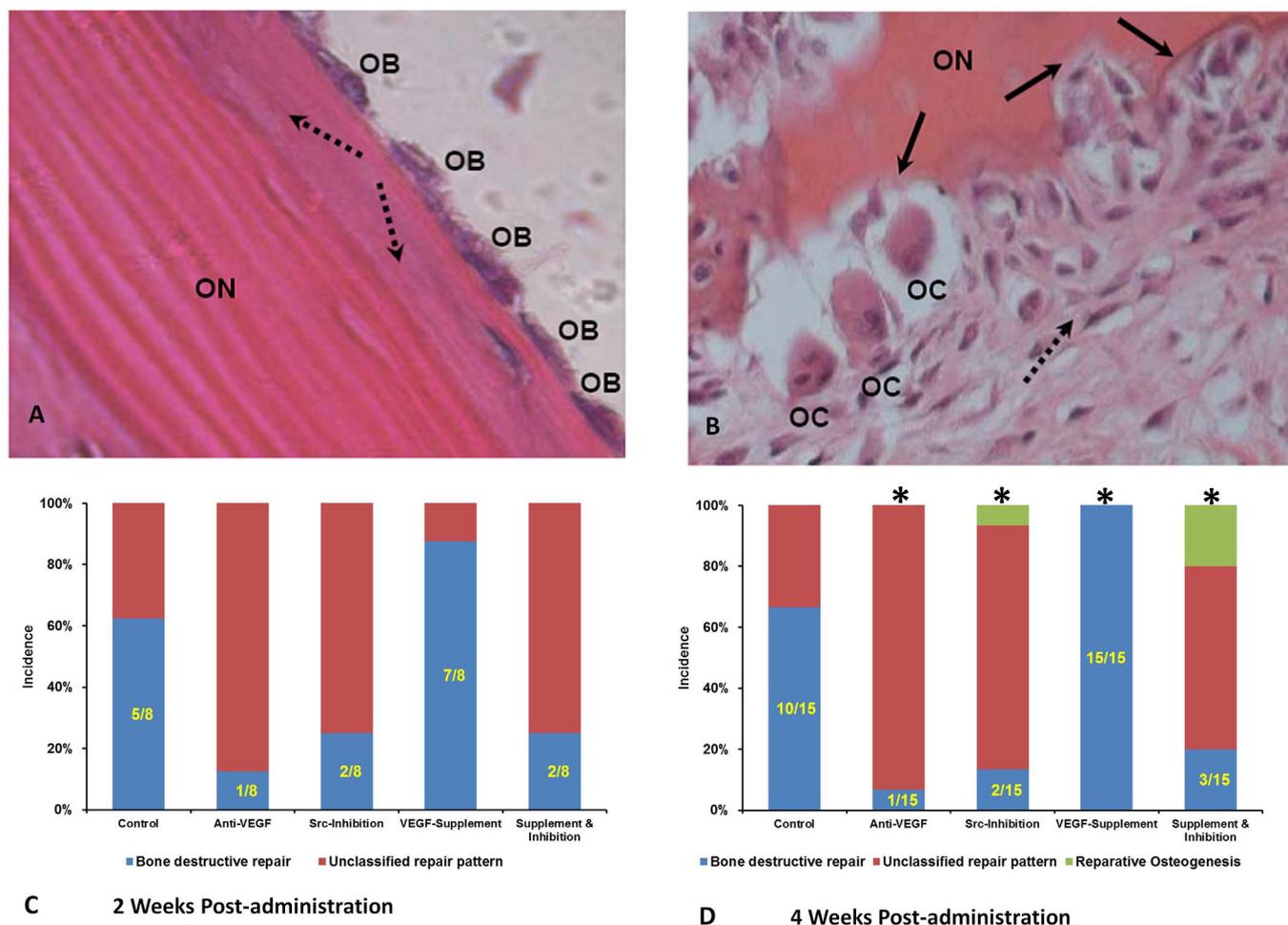

Figure 1 | Osteonecrosis Lesion Differentiation and Classification at 2 weeks and 4 weeks Post-administration. (A). Appositional bone formation (dashed arrows) with osteoblasts (OB) around the necrotic bone (ON), defined as ‘reparative osteogenesis’. (B). Eroded bone surface (solid arrows) with osteoclasts (OC) around the necrotic bone (ON) during fibrous tissue creep (dashed arrow), defined as ‘destructive repair’. (C & D). The incidence of the destructive repair in the Anti-VEGF Group, Src-Inhibition Group and Supplement & Inhibition Group was all lower than that in the Control Group, whereas it was higher in the VEGF-Supplement Group when compared to the Control Group at 2 weeks and 4 weeks Post-administration. $N = 8$ for 2 Weeks Post-administration, $N = 15$ for 4 Week Post-administration, Fisher’s exact probability test, * $P < 0.05$ vs Control.

for both). It remained almost constant in the Control Group and increased gradually without significance in Src-Inhibition Group.

For the permeability index (‘permeability surface area product per unit volume of tissue’, PSp), a significantly different pattern of PSp change over time in VEGF-Supplement Group, Src-Inhibition Group, Supplement & Inhibition Group and Ant-VEGF Group compared to Control Group was evidenced by the General Linear Model (GLM) ($P < 0.05$ for interaction between ‘Time’ and ‘Group’). The PSp in the Src-Inhibition Group, Supplement & Inhibition Group and Ant-VEGF Group decreased continuously and significantly from baseline at 2 weeks and 4 weeks post-administration (−29% for Src-Inhibition Group, −21% Supplement & Inhibition Group and −30% for Ant-VEGF Group at week 2 and −39% for Src-Inhibition Group, −28% Supplement & Inhibition Group and −36% for Ant-VEGF Group $P < 0.05$ for all); while it increased continuously from Baseline in VEGF-Supplement Group at 2 weeks and 4 weeks post-administration (19% at week 2 and 23% at week 4, $P < 0.05$ for both). It remained almost constant in the Control Group (Figure 3).

Micro-CT based Angiography of Intraosseous Vasculature.

Figure 4 presents representative 3-D angiograms and histograms depicting the size of angiographic structures. The Control Group showed large-sized (400 ~ 600 μm) vessel-like structures (VLS)

surrounded by both fewer small-sized (36 ~ 200 μm) VLS and many medium-sized (200 ~ 400 μm) disseminated leakage particle-like structures (DLPLS); The Anti-VEGF Group showed only dilated and large-sized VLS, but neither small-sized VLS nor medium-sized DLPLS; The Src-Inhibition Group showed some dilated and large-sized VLS surrounded by more small-sized VLS but no medium-sized DLPLS compared to Control Group; In the VEGF-Supplement Group, although there are more small-sized VLS, but there are also more medium-sized DLPLS compared to the control; In the Supplement & Inhibition Group, there are more small-sized VLS with nearly no medium-sized DLPLS compared to Control Group (Figure 4A).

In the histogram, the Control Group showed neither a continuous increase in small-sized VLS nor a continuous decrease in DLPLS when compared with the baseline. A continuous decrease in medium-sized DLPLS after administration in the Anti-VEGF Group, Src-Inhibition Group and Supplement & Inhibition Group was found with similar changing pattern. A continuous slight increase in small-sized VLS after administration was found in the Src-Inhibition Group, and a continuous significant increase in small-sized VLS after administration was found in both the VEGF-Supplement Group and Supplement & Inhibition Group, whereas a continuous decrease in small-sized VLS was only found in the Anti-VEGF Group (Figure 4B).

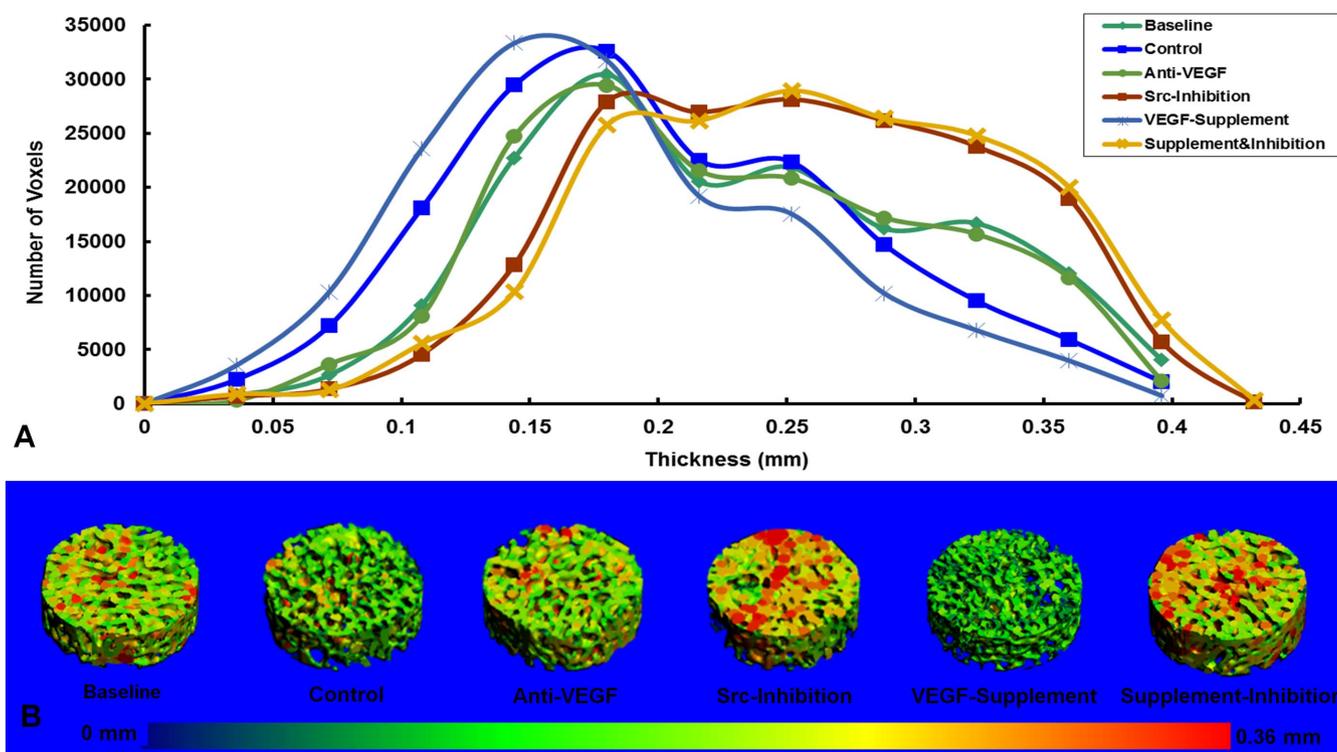

Figure 2 | Shift of the trabecular structural profile during osteonecrotic lesion repair in different groups. (A). Size distribution of trabecular bone of osteonecrotic lesion at 4-weeks post-administration in different groups. (B). Representative 3-D structure of trabecular bone of osteonecrotic lesion at 4-weeks post-administration in different groups. N = 7

Histomorphometry of Marrow Circulation. Figure 5 presents histomorphometry of marrow circulation at 0, 2, 4 weeks post administration, including micro-vessel density (MVD), edema area (EA), and leakage particle size distribution. EA in the Anti-VEGF Group, Src-Inhibition Group and Supplement & Inhibition Group decreased continuously and significantly with similar changing pattern from the baseline after administration, whereas it was almost remained in the Control Group and even increased continuously and significantly in the VEGF-Supplement Group (Figure 5B). MVD in the Anti-VEGF Group decreased continuously and significantly from the baseline after administration, whereas it was almost maintained in the Control Group, increased slightly and continuously in the Src-Inhibition Group, and even increased continuously and significantly in the VEGF-Supplement Group and Supplement & Inhibition Group (Figure 5C). In comparison with the Control Group, leakage particles were less found in the Anti-VEGF Group, Src-Inhibition Group and Supplement & Inhibition Group, whereas there were a lot of leakage particles in the VEGF-Supplement Group (Figure 5D).

Expression of phosphorylated Src and total Src in Bone Marrow. Phosphorylated Src protein expression in the Anti-VEGF Group, Src-Inhibition Group and Supplement & Inhibition Group was decreased continuously and significantly from the baseline with similar changing pattern after administration, whereas it did not change in the Control Group or further significantly increased in the VEGF-Supplement Group. On the other hand, the total Src expression level remained stable from baseline to 4 weeks post administration, and did not show difference among groups (Figure 6).

Discussion

This study specifically investigated the effect of Src inhibitor on the VEGF mediating vascular hyperpermeability and bone destruction

within steroid-associated osteonecrotic lesions in rabbits with low-level marrow stem-cell-pool (MSCP) after initial osteonecrotic lesion formation. Results from the dynamic MRI perfusion function index, Micro-CT-based angiography, and histomorphometry of marrow circulation consistently demonstrated that anti-VEGF reduced both neovascularization and permeability, whereas a Src inhibitor did not reduce neovascularization but did reduce permeability. In addition, immunoblotting for phosphorylated Src also demonstrated significantly decreased Src phospho-Y418 levels in the Src-Inhibition, Anti-VEGF and Supplement & Inhibition Groups at each post-administration time point. Taken together, these results suggest that uncontrolled VEGF-Src signaling underlies the observed continuous increase in vascular permeability during inadequate repair of steroid-associated osteonecrosis, which is consistent with a recent consensus that normal vascular turnover requires precise spatiotemporal control of VEGF expression²⁸. Accordingly, it encourages use of a selective blockade strategy of Src signaling for both maintaining VEGF-mediated angiogenesis and abolishing VEGF-mediated permeability to facilitate repair.

The histopathological results from lesion classification in this study showed that anti-VEGF inhibited destructive repair after osteonecrotic lesion formation, as evidenced by both significantly reduced incidence of destructive repair and the no significantly shifted size distribution curve of trabecular thickness in Anti-VEGF Group compared to the Baseline. In contrast, VEGF promoted destructive repair as evidenced by 100% incidence of destructive repair and moderately left shifted size distribution curve of trabecular thickness in VEGF-Supplement Group compared to the Control. VEGF is a chemoattractant for osteoclasts to induce osteoclastogenesis *in vitro* and *in vivo* through a matrix metalloproteinase 9-dependent mechanism, which is similar to signaling pathways involving receptor activator of NF-kappaB ligand (RANKL)^{13,29–31}. These data suggest a potential link between uncontrolled VEGF signaling and destructive repair of steroid-associated osteonecrotic lesions for test-

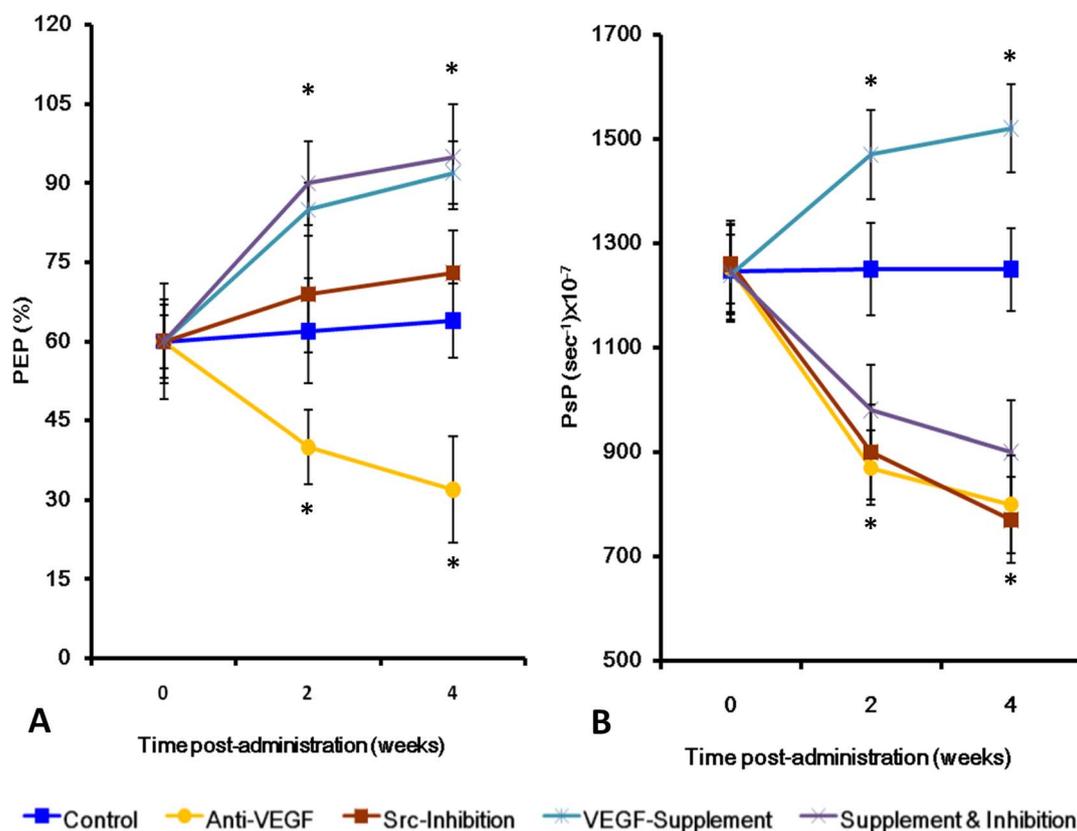

Figure 3 | Time course changes in dynamic magnetic resonance imaging (MRI)-derived vascular function indices in different groups. (A). The PEP (vascularization index) in the VEGF-Supplement Group and Supplement & Inhibition Group Increased continuously and significantly from baseline at 2 weeks and 4 weeks post-administration; while it decreased continuously from Baseline in Anti-VEGF Group at 2 weeks and 4 weeks post-administration. (B). The Psp (Permeability index) in the Src-Inhibition Group, Supplement & Inhibition Group and Ant-VEGF Group decreased continuously and significantly from baseline at 2 weeks and 4 weeks post-administration; while it increased continuously from Baseline in VEGF-Supplement Group at 2 weeks and 4 weeks post-administration. N = 15, Two-way repeat measure ANOVA, *P < 0.05 vs Control at corresponding time point.

ing a therapeutic strategy by blocking uncontrolled VEGF signaling, which not only challenges the traditionally held opinion that enhanced VEGF signaling might augment bone repair, but also raises an emerging concept that uncontrolled VEGF signaling could induce destructive repair when MSCP is at a continuously low level.

On the other hand, the study showed that a Src inhibitor moderately promoted reparative osteogenesis after osteonecrotic lesion formation, as evidenced by both the moderately increased incidence of reparative osteogenesis and moderately right shifted size distribution curve of trabecular thickness in the Src-Inhibition and Supplement &

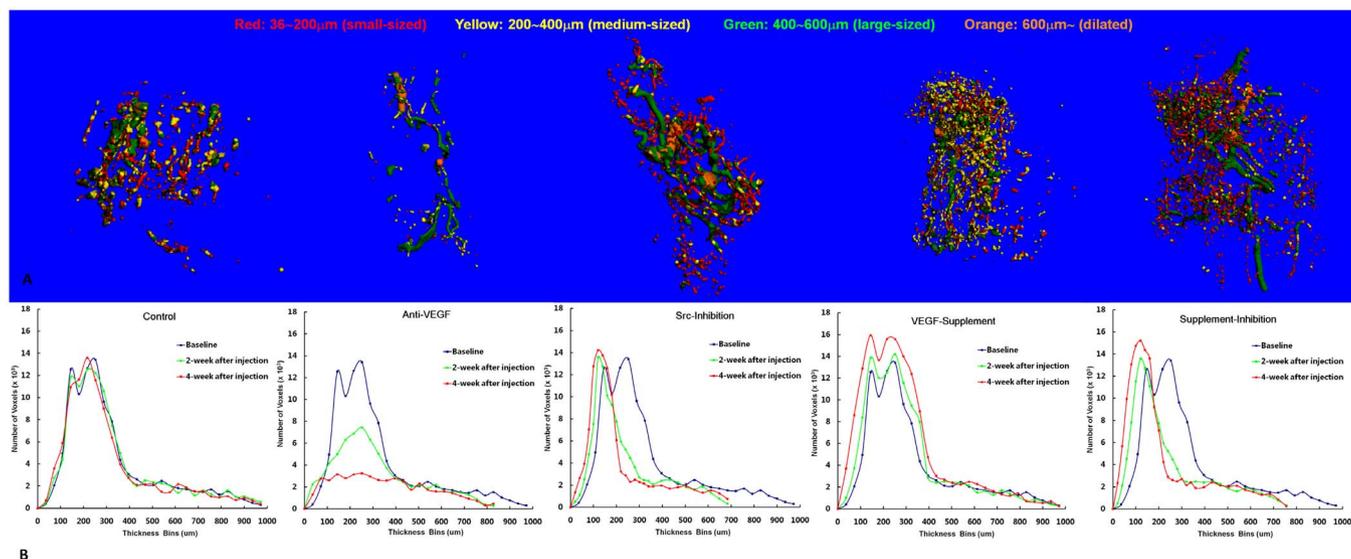

Figure 4 | Angiographic analyses of the size and thickness of the vessel structures in the bilateral proximal femora of rabbits. (A). Representative 3-D angiogram at 4 weeks post-administration in different groups. (B) Size distribution of angiographic structure 4 weeks post-administration in different groups. N = 8

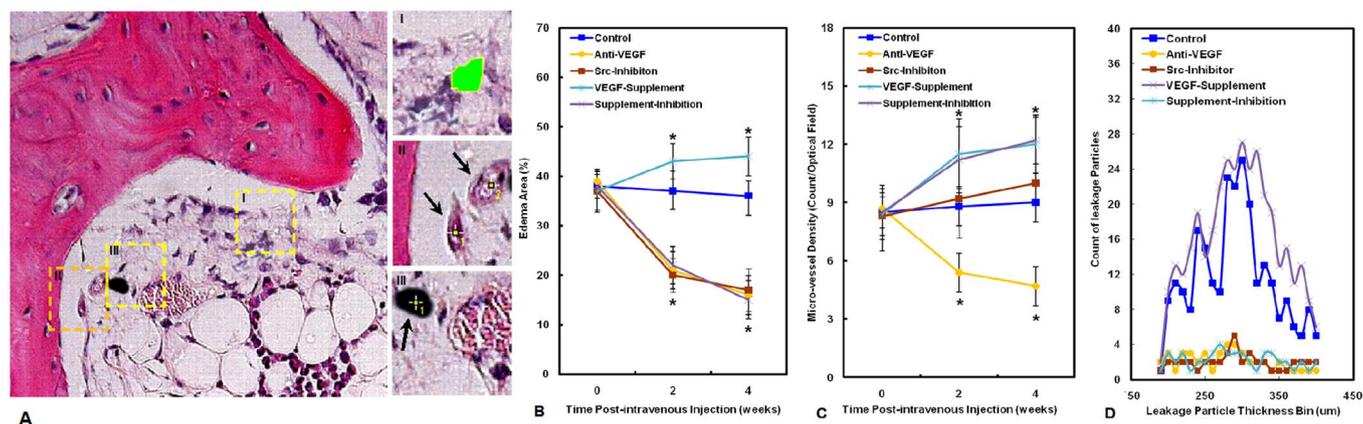

Figure 5 | Histomorphometric analyses of the bone marrow circulation. (A). Analysis procedure of edema area (region I in the left image and indicated by green color in the right enlarged image), micro vessel density (region II in the left image and indicated by arrows in the right enlarged image) and size distribution of leakage particles (region III in the left image and indicated by arrow in the right enlarged image) in different groups using Image J software. (B). Time-course change in edema area post-administration in different groups. (C). Time-course change in micro vessel density post-administration in different groups. (D). Comparison of size distribution of leakage particles in different groups. N = 8, One-way ANOVA with Student-Newman-Keuls post hoc test, *P < 0.05 vs Control at corresponding time point.

Inhibition Groups as compared with the Control. This could be explained by the significantly reduced vascular permeability caused by the Src inhibitor to avoid diverting blood away from the lesion center towards its periphery and accordingly facilitating delivery of oxygen and nutrients to local lesions for tissue reconstructural repair³². These

results also suggest a potential causal relationship between continuous hyperpermeability and inactive reparative osteogenesis for testing a therapeutic strategy via blockade of uncontrolled Src signaling.

This time, we used a Src inhibitor PP1 to modulate the phosphorylated Src expression level, and further examined the vascular and

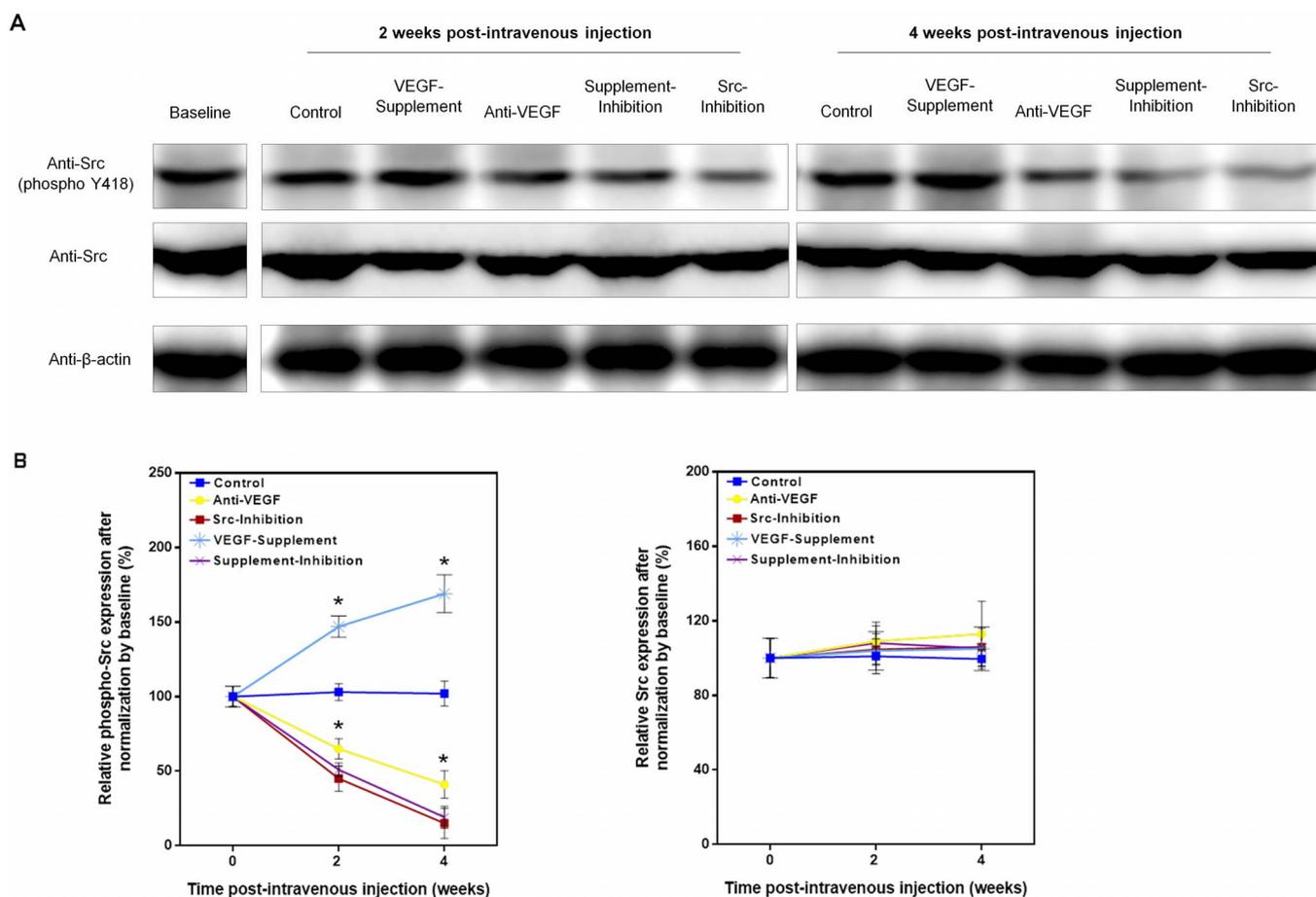

Figure 6 | Expression of phosphorylated Src and total Src in bone marrow in different groups. (A). Representative electrophoresis bands for bone marrow phosphorylated Src and total Src expression at baseline and in each treatment group at 2 and 4 weeks post-intravenous injection. (B). Time-course changes in bone marrow phosphorylated Src expression and total Src expression in each group. N = 8, One-way ANOVA with Student-Newman-Keuls post hoc test, *P < 0.05 vs Control at corresponding time point.



skeletal impact of the intervention. PP1 (4-amino-5-(4-methylphenyl)-7-(*t*-butyl)pyrazolo(3,4-*d*)pyrimidine) is a cell-permeable pyrazolopyrimidine compound that inhibits Src activity with IC₅₀ of 170 nM³³. Dr. Weis et al. used it to block Src Y418 phosphorylation by intravenous injection in mice⁹. Dr. Zan et al. injected PP1 in to a focal cerebral ischemia rat model, and demonstrated that PP1 effectively decreased Src Y418 phosphorylation level and reduced the vascular permeability in the rat brain³⁴. In the present study, PP1 was intravenously administrated at a dose of 0.3 mg/kg according to dose conversion principle among different animals^{35,36}, which corresponded to the effective dose for anti-permeability in previous two studies. The efficacy of systemic administration of PP1 was also verified in this study, as evidenced by significantly decreased phosphorylated Src expression in Src-Inhibition Group and Supplement & Inhibition Group.

Putting together, we demonstrated Supplement & Inhibition Group showed sound repair outcome, as demonstrated by lower destructive repair incidence, thicker trabecular structure profile, better neovascularization, and lower permeability compared to Control Group. It suggested that supplement of VEGF while inhibiting Src could be a new therapeutic strategy for steroid-associated osteonecrotic patients with high risk of subchondral collapse.

Methods

Experimental Design. Male 28-week-old New-Zealand white rabbits with body weight of 4 ~ 5 kg were housed at the Animal house in Institute for Advancing Translational Medicine in Bone & Joint Diseases in Hong Kong Baptist University and received a standard laboratory diet and water *ad libitum*. All experimental protocols were approved by the Animal Experiment Ethics Committee of Institute for Advancing Translational Medicine in Bone & Joint Diseases in Hong Kong Baptist University (Ref No. TMBJ/12/NR). The methods were carried out in accordance with the approved guidelines and the surgical operation was officially approved by Hong Kong government (Ref No. (12–30) in DH/HA&P/8/2/6 Pt.2). Based on our established protocol for inducing steroid-associated osteonecrosis development^{7,24–26}, all the rabbits were intravenously injected once with 10 μg/kg body weight of lipopolysaccharide (*Escherichia coli* 0111:B4, Sigma-Aldrich, USA) on day 0. After 24 hours, three injections of 20 mg/kg body weight of methylprednisolone (Pharmacia & Upjohn, USA) were given intramuscularly at a 24-hour interval. At 0 (pre-induction/baseline) and 1 week after induction, bone marrow aspiration from iliac crest was conducted to determine size of marrow stem cell pool (SI-MSCP) in hematopoietic and mesenchymal compartment according to our published protocol⁷. At 2 weeks after induction, 121 rabbits with a decrease of at least 70% in SI-MSCP of both mesenchymal and hematopoietic compartment were identified as high riskers for progress to destructive repair within osteonecrotic lesions according to the published findings⁷. The selected rabbits were systemically administrated by intravenous injection with either Anti-VEGF antibody (recombinant humanized monoclonal anti-VEGF at 33 mg/kg/two weeks, Anti-VEGF Group, *n* = 23) or VEGF (recombinant human VEGF at 0.05 mg/kg/two weeks, VEGF-Supplement Group, *n* = 23) or Src inhibitor (PP1, selective inhibitor of Src activity with IC₅₀ of 170 nM, 0.3 mg/kg/two weeks), Src-Inhibition Group, *n* = 23) or a combination of VEGF and Src inhibitor (recombinant human VEGF at 0.05 mg/kg/two weeks and Src inhibitor PP1 at 0.3 mg/kg/two weeks, Supplement & Inhibition Group, *n* = 23) and control vehicle (Saline, Control Group, *n* = 23) for 4 weeks. Six rabbits were sacrificed as baseline before administration. The sample size in each group was calculated according to our published paper⁷. At 0, 2 and 4 weeks after administration, *in vivo* dynamic MRI was performed on proximal femora for vascularization index and permeability index, respectively. After finishing dynamic MRI scan, euthanasia was also executed at 2 (*n* = 8) and 4 (*n* = 15) weeks after administration in each group. Bilateral proximal femora were dissected after sacrifice for the following evaluation on intraosseous vasculature, including three-dimensional angiography by micro-CT and two-dimensional histomorphometry of marrow circulation by optical microscopy. Repair pattern of osteonecrotic lesions was both qualitatively classified by histopathology and quantitatively differentiated by micro-CT. Local phosphorylated Src protein expression was quantified by immunoblotting.

Pre-euthanasia Evaluation on Vascular Function. For Dynamic MRI-derived vascular function index, rabbits were anesthetized with 2.5% sodium pentobarbital (0.4 ml/kg) and then placed in the prone position with lower limbs flexed for MRI scanning using a 1.5-T superconducting system (ACS-NT Intera; Philips Medical Systems, Best, The Netherlands) with a maximum gradient strength of 30 mT/m. A bolus of dimeglumine gadopentetate (Magnevist; Schering, Berlin, Germany) (0.3 mmol/kg/body weight) was rapidly injected by an automatic pump linked to a previously placed 21-gauge catheter into an auditory vein. Dynamic MRI scans were performed in the prescribed plane with the following parameters: short T1-weighted gradient echo sequence, TR/TE = 4/1.4 msec, flip angle = 15, slice thickness = 5 mm, in-plane resolution = 0.86 × 0.86 mm, average = 1. The temporal resolution

was approximately 0.6 s per image acquisition. A series of dynamic images were obtained in 600 s to cover the wash-out phase^{32,37,38}. The vascularization index ‘Peak Enhancement Percentage’ (PEP) and permeability index ‘Permeability Surface Area Product per Unit Volume of Tissue’ (PSP) were accordingly calculated using our established protocol^{24,25}.

Post-euthanasia Evaluation. Under general and deep anesthesia with 2.5% sodium pentobarbital by intravenous instillation (0.4 ml/kg), the rabbit abdominal cavity was opened for perfusion with a conflated radiopaque silicone rubber with a combination of neutral buffered formalin (10%) and heparinized normal saline (50 U/ml) using our established protocol^{24,25,39,40}. Then, trabecular structure of osteonecrotic lesion in bilateral proximal femoral samples was quantitatively differentiated by micro-CT. After that, the completely decalcified proximal femoral samples by ethylenediaminetetraacetic acid were subjected to Micro-CT-based angiography. Thereafter, the decalcified proximal femur was embedded in paraffin and sectioned at 6 μm thickness along the coronal plane to classify the osteonecrotic lesion repair process with histomorphometry of marrow circulation by OM and local phosphorylated Src by expression by immunoblotting, respectively.

Quantificational Differentiation of Trabecular Structure in Osteonecrotic Lesion: Proximal parts of bilateral un-decalcified femoral samples were taken for measurement of trabecular structure in osteonecrotic lesion using our established protocol^{24,25}. A histogram was generated to display the size (thickness) distribution of trabecular bone. A color-coded scale was mapped to the surface of the 3-D image to produce a visual representation of the size distribution of trabecular bone^{24,39,41}.

Classification of Osteonecrotic Lesion Repair: Classification of osteonecrotic lesion repair was blindly made by two pathologists using OM (Aixoplan with Spot RT digital camera, Zeiss, Germany). Osteonecrotic lesion formation was identified based on diffuse presence of empty lacunae or pyknotic nuclei of osteocytes in bone trabeculae, accompanied by surrounding bone marrow necrosis⁴². Appositional bone formation with osteoblast-like cells around the osteonecrotic lesion was classified as ‘Reparative Osteogenesis’, whereas granulation tissue creep linked to necrotic bone resorption was classified as ‘Destructive Repair’⁴³. Rabbits with no dominant ‘Reparative Osteogenesis’ or ‘Destructive Repair’ were termed ‘unclassified’.

Micro-CT-based Micro-angiography for Vascular Architecture: Proximal parts of bilateral decalcified femoral samples were taken for intraosseous 3-D Micro-CT-based micro-angiography using our established protocol^{24,25}. A histogram was generated to display the size (thickness) distribution of angiographic structure. A color-coded scale was mapped to the surface of the 3-D image to produce a visual representation of the size distribution of angiographic structures^{24,39,41}.

Histomorphometry of Marrow Circulation: For micro-vessel density (MVD), fifteen successive hematoxylin and eosin-stained 6-μm-thick sections from every decalcified sample were scanned initially at low magnification and then at high magnification to identify vascular ‘hot-spots’^{44,45} using the Optical Microscope imaging system (Zeiss). Selection of the hot-spot has been adopted as a standard procedure for angiogenesis studies in both solid neoplasms and for hematological oncology⁴⁶. It is thought that such areas of increased concentration of micro-vessels may represent the emergence of a neoplastic clone with a higher angiogenic potential⁴⁷. For each countable micro-vessel, an outline was traced to calculate the total count of micro-vessels per total examined optical fields in those successive sections from bilateral decalcified femoral samples in one rabbit (Micro-vessel Density) using image analysis software (ImageJ 1.32j; NIH, USA). For edema area (EA), the above histological sections were scanned to identify the interstitial marrow edema zone by OM. For each section, four randomly selected fields (up, down, left, right) were examined. The marrow edema zone was automatically traced by thresholding using ImageJ 1.32j²⁴. The total area of the edema zone per total examined optical field area in those successive sections from bilateral decalcified femoral samples (Edema Area) in one rabbit were calculated accordingly. For size distribution of leakage particles, the above sections were examined with OM to identify leakage particles in the region corresponding to the scanned volume of interest during the above-mentioned Micro-CT-based micro-angiography. An easily distinguished black radiopaque particle (perfused angiographic substance) outside of a blood vessel was defined as a leakage particle. For each leakage particle, the outline was manually traced to quantify its area and perimeter using ImageJ 1.32j. Based on the stereology principle in bone histomorphometry⁴⁸, leakage particle size was calculated as follows: Thickness = 2000/1.199 × (Area/Perimeter). A histogram to display the size distribution of all the leakage particles in those successive sections from bilateral decalcified femoral samples in one rabbit was generated using Excel 2007 (Microsoft, USA).

Local Marrow phosphorylated Src protein and total Src protein expression by Immunoblotting: Marrow tissues were harvested and lysed in homogenization RIPA Lysis Buffer (R2031-75, United States Biological, USA). Homogenates were pre-centrifuged at 2,500 g for 10 min at 4°C, and the collected supernatant was centrifuged at 105,000 g for 0.5 h at 4°C. Protein concentration of the tissue lysate was determined by the BCA protein assay kit (#23225, Pierce, USA). Protein (20 μg) was heated at 95°C for 4 min in gel-loading buffer (Sigma), subjected to 10% SDS-PAGE, and then transferred to a PVDF membrane (Bio-Rad, USA) using a TRANS-BLOT SD Semi-dry Transfer Cell (Bio-Rad). After blocking with 5% defatted milk for 0.5 h, the membrane was incubated with primary antibody, i.e., anti-Src phospho-Y418 at 1:500 (Biosource International USA)⁴⁹, anti-Src at 1:500 (Biosource International, USA) and β-actin (as an internal control) at 1:2000 overnight, followed by incubation with a secondary antibody (anti-goat IgG at 1:1000; Santa Cruz Biotechnology) conjugated to horseradish peroxidase for 1 h. Proteins (Src-phospho-Y418) were visualized by chemiluminescence with the ECL plus Immunoblotting Detection



System (Pierce), and then Src-phospho-Y418 and total Src expressions were normalized to the band intensity of β -actin using a molecular imager system (Bio-Rad). Data presented are representative of at least three separate experiments.

Data analysis. For statistical analysis, data are expressed as the mean \pm SD. Data from repeated measurements (MRI-derived vascular function index) was analyzed by Two-way repeated measures ANOVA. Data from non-repeated measurements, including micro vessel density, edema area, and protein expression level, were analyzed by one-way analysis of variance with post hoc multiple comparison tests (Student-Newman-Keuls test when equal variance was assumed, or Games-Howell test when equal variance was not assumed). Fisher's exact probability test was performed to determine the difference in incidence data (reparative osteogenesis and destructive repair) among groups. All statistical analyses were performed using SPSS 10.0 (SPSS, Chicago, IL, USA). The statistical significance level was $P < 0.05$.

- Garin, E. H., Sleasman, J. W., Richard, G. A., Iravani, A. A. & Fennell, R. S. Pulsed methylprednisolone therapy compared to high dose prednisone in systemic lupus erythematosus nephritis. *Eur J Pediatr* **145**, 380–3 (1986).
- So, L. K. *et al.* Development of a standard treatment protocol for severe acute respiratory syndrome. *Lancet* **361**, 1615–7 (2003).
- Marston, S. B., Gillingham, K., Bailey, R. F. & Cheng, E. Y. Osteonecrosis of the femoral head after solid organ transplantation: a prospective study. *J Bone Joint Surg Am* **84-A**, 2145–51 (2002).
- Assouline-Dayana, Y., Chang, C., Greenspan, A., Shoenfeld, Y. & Gershwin, M. E. Pathogenesis and natural history of osteonecrosis. *Semin Arthritis Rheum* **32**, 94–124 (2002).
- Griffith, J. F. *et al.* Osteonecrosis of hip and knee in patients with severe acute respiratory syndrome treated with steroids. *Radiology* **235**, 168–75 (2005).
- He, W. *et al.* [Study on correlation between pain grading, stage of necrosis and bone marrow-edema in nontraumatic osteonecrosis of femoral head]. *Zhongguo Xiu Fu Chong Jian Wai Ke Za Zhi* **22**, 299–302 (2008).
- Zhang, G. *et al.* Continuous occurrence of both insufficient neovascularization and elevated vascular permeability in rabbit proximal femur during inadequate repair of steroid-associated osteonecrotic lesions. *Arthritis Rheum* **60**, 2966–77 (2009).
- van Bruggen, N. *et al.* VEGF antagonism reduces edema formation and tissue damage after ischemia/reperfusion injury in the mouse brain. *J Clin Invest* **104**, 1613–20 (1999).
- Weis, S. *et al.* Src blockade stabilizes a Flk/cadherin complex, reducing edema and tissue injury following myocardial infarction. *J Clin Invest* **113**, 885–94 (2004).
- Hoeben, A. *et al.* Vascular endothelial growth factor and angiogenesis. *Pharmacol Rev* **56**, 549–80 (2004).
- Kim, H. K. *et al.* Increased VEGF expression in the epiphyseal cartilage after ischemic necrosis of the capital femoral epiphysis. *J Bone Miner Res* **19**, 2041–8 (2004).
- Vadasz, Z., Misselevich, I., Norman, D., Peled, E. & Boss, J. H. Localization of vascular endothelial growth factor during the early reparative phase of the rats' vessels deprivation-induced osteonecrosis of the femoral heads. *Exp Mol Pathol* **77**, 145–8 (2004).
- Henriksen, K., Karsdal, M., Delaisse, J. M. & Engsig, M. T. RANKL and vascular endothelial growth factor (VEGF) induce osteoclast chemotaxis through an ERK1/2-dependent mechanism. *J Biol Chem* **278**, 48745–53 (2003).
- Yang, Q. *et al.* VEGF enhancement of osteoclast survival and bone resorption involves VEGF receptor-2 signaling and beta3-integrin. *Matrix Biol* **27**, 589–99 (2008).
- Yeatman, T. J. A renaissance for SRC. *Nat Rev Cancer* **4**, 470–80 (2004).
- Eliceiri, B. P. *et al.* Selective requirement for Src kinases during VEGF-induced angiogenesis and vascular permeability. *Mol Cell* **4**, 915–24 (1999).
- Boyce, B. F., Yoneda, T., Lowe, C., Soriano, P. & Mundy, G. R. Requirement of pp60c-src expression for osteoclasts to form ruffled borders and resorb bone in mice. *J Clin Invest* **90**, 1622–7 (1992).
- Soriano, P., Montgomery, C., Geske, R. & Bradley, A. Targeted disruption of the c-src proto-oncogene leads to osteopetrosis in mice. *Cell* **64**, 693–702 (1991).
- Schwartzberg, P. L. *et al.* Rescue of osteoclast function by transgenic expression of kinase-deficient Src in src-/- mutant mice. *Genes Dev* **11**, 2835–44 (1997).
- Hall, T. J., Schaublin, M. & Missbach, M. Evidence that c-src is involved in the process of osteoclastic bone resorption. *Biochem Biophys Res Commun* **199**, 1237–44 (1994).
- Violette, S. M. *et al.* Bone-targeted Src SH2 inhibitors block Src cellular activity and osteoclast-mediated resorption. *Bone* **28**, 54–64 (2001).
- Edwards, J. C., Cohen, C., Xu, W. & Schlesinger, P. H. c-Src control of chloride channel support for osteoclast HCl transport and bone resorption. *J Biol Chem* **281**, 28011–22 (2006).
- Zhang, G. *et al.* Activated Src phosphorylation accompanied by both vascular hyperpermeability and dominant bone resorption during destructive repair of steroid-associated osteonecrotic lesions in rabbits. *Bone* **47**, S401–S401 (2010).
- Qin, L. *et al.* Multiple biomaging modalities in evaluation of an experimental osteonecrosis induced by a combination of lipopolysaccharide and methylprednisolone. *Bone* **39**, 863–71 (2006).
- Zhang, G. *et al.* Epimedium-derived phytoestrogen exert beneficial effect on preventing steroid-associated osteonecrosis in rabbits with inhibition of both thrombosis and lipid-deposition. *Bone* **40**, 685–92 (2007).
- Zhang, G. *et al.* Constitutional flavonoids derived from Epimedium dose-dependently reduce incidence of steroid-associated osteonecrosis not via direct action by themselves on potential cellular targets. *PLoS One* **4**, e6419 (2009).
- Zhang, G. *et al.* A novel semisynthesized small molecule icaritin reduces incidence of steroid-associated osteonecrosis with inhibition of both thrombosis and lipid-deposition in a dose-dependent manner. *Bone* **44**, 345–56 (2009).
- Jain, R. K. Normalization of tumor vasculature: an emerging concept in antiangiogenic therapy. *Science* **307**, 58–62 (2005).
- Engsig, M. T. *et al.* Matrix metalloproteinase 9 and vascular endothelial growth factor are essential for osteoclast recruitment into developing long bones. *J Cell Biol* **151**, 879–89 (2000).
- Niida, S. *et al.* Vascular endothelial growth factor can substitute for macrophage colony-stimulating factor in the support of osteoclastic bone resorption. *J Exp Med* **190**, 293–8 (1999).
- Sipola, A., Nelo, K., Hautala, T., Ilvesaro, J. & Tuukkanen, J. Endostatin inhibits VEGF-A induced osteoclastic bone resorption in vitro. *BMC Musculoskelet Disord* **7**, 56 (2006).
- Weis, S. M. & Chereshe, D. A. Pathophysiological consequences of VEGF-induced vascular permeability. *Nature* **437**, 497–504 (2005).
- Hanke, J. H. *et al.* Discovery of a novel, potent, and Src family-selective tyrosine kinase inhibitor. Study of Lck- and FynT-dependent T cell activation. *J Biol Chem* **271**, 695–701 (1996).
- Zan, L. *et al.* Src regulates angiogenic factors and vascular permeability after focal cerebral ischemia-reperfusion. *Neuroscience* **262**, 118–28 (2014).
- Reagan-Shaw, S., Nihal, M. & Ahmad, N. Dose translation from animal to human studies revisited. *FASEB J* **22**, 659–61 (2008).
- Huang, J. H., Huang, X. L. & Chen, Y. Dose conversion among different animals and healthy volunteers in pharmacological study. *Chinese Journal of Clinical Pharmacology and Therapy* **9**, 1069–72 (2004).
- Bogin, L., Margalit, R., Mispelter, J. & Degani, H. Parametric imaging of tumor perfusion using flow- and permeability-limited tracers. *J Magn Reson Imaging* **16**, 289–99 (2002).
- de Bazelaire, C. *et al.* Comprehensive model for simultaneous MRI determination of perfusion and permeability using a blood-pool agent in rats rhabdomyosarcoma. *Eur Radiol* **15**, 2497–505 (2005).
- Duvall, C. L., Taylor, W. R., Weiss, D. & Gulberg, R. E. Quantitative microcomputed tomography analysis of collateral vessel development after ischemic injury. *Am J Physiol Heart Circ Physiol* **287**, H302–10 (2004).
- Qin, L., Mak, A. T., Cheng, C. W., Hung, L. K. & Chan, K. M. Histomorphological study on pattern of fluid movement in cortical bone in goats. *Anat Rec* **255**, 380–7 (1999).
- Zhang, G. *et al.* Flavonoids derived from herbal Epimedium Brevicornum Maxim prevent OVX-induced osteoporosis in rats independent of its enhancement in intestinal calcium absorption. *Bone* **38**, 818–25 (2006).
- Yamamoto, T., Irisa, T., Sugioka, Y. & Sueishi, K. Effects of pulse methylprednisolone on bone and marrow tissues: corticosteroid-induced osteonecrosis in rabbits. *Arthritis Rheum* **40**, 2055–64 (1997).
- Plenk, H. Jr. *et al.* Magnetic resonance imaging and histology of repair in femoral head osteonecrosis. *Clin Orthop Relat Res* **386**, 42–53 (2001).
- Kini, A. R., Kay, N. E. & Peterson, L. C. Increased bone marrow angiogenesis in B cell chronic lymphocytic leukemia. *Leukemia* **14**, 1414–8 (2000).
- Padro, T. *et al.* Increased angiogenesis in the bone marrow of patients with acute myeloid leukemia. *Blood* **95**, 2637–44 (2000).
- Hlatky, L., Hahnfeldt, P. & Folkman, J. Clinical application of antiangiogenic therapy: microvessel density, what it does and doesn't tell us. *J Natl Cancer Inst* **94**, 883–93 (2002).
- Rak, J. W., St Croix, B. D. & Kerbel, R. S. Consequences of angiogenesis for tumor progression, metastasis and cancer therapy. *Anticancer Drugs* **6**, 3–18 (1995).
- Parfitt, A. M. *et al.* Bone histomorphometry: standardization of nomenclature, symbols, and units. Report of the ASBMR Histomorphometry Nomenclature Committee. *J Bone Miner Res* **2**, 595–610 (1987).

Acknowledgments

We thank Dr. Ling Qin and Dr. James Griffith for discussion and providing technical support. This work was supported by the Hong Kong General Research Fund (12102914 and HKBU 478312), Interdisciplinary Research Matching Scheme (IRMS) of Hong Kong Baptist University (RC-IRMS/13-14/02 and RC-IRMS/13-14/03), the Science and Technology Innovation Commission of Shenzhen Municipality (SCM-2013-SZTIC-001), Natural Science Foundation Council (81272045 and 81401833).

Author contributions

G.Z., A.P.L. and B.T.Z. designed the study; Y.X.H., J.L., B.S.G., Y.X.W., X.H.P., D.F.L. and T.T. conducted the experiment; Y.X.H., J.L., B.S.G. and S.L.P. analyzed the data; Y.X.H., J.L., B.S.G. wrote the manuscript; G.Z., A.P.L., B.T.Z., Z.C.L., Z.X.B., S.L.P. and Y.C. revised the manuscript; G.Z., A.P.L. and B.T.Z. approved final version of the manuscript and took responsibility for the integrity of the data.



Additional information

Supplementary information accompanies this paper at <http://www.nature.com/scientificreports>

Competing financial interests: The authors declare no competing financial interests.

How to cite this article: He, Y.-X. *et al.* Src inhibitor reduces permeability without disturbing vascularization and prevents bone destruction in steroid-associated osteonecrotic lesions in rabbits. *Sci. Rep.* 5, 8856; DOI:10.1038/srep08856 (2015).



This work is licensed under a Creative Commons Attribution 4.0 International License. The images or other third party material in this article are included in the article's Creative Commons license, unless indicated otherwise in the credit line; if the material is not included under the Creative Commons license, users will need to obtain permission from the license holder in order to reproduce the material. To view a copy of this license, visit <http://creativecommons.org/licenses/by/4.0/>